



# Anatomic variant of the internal jugular vein and its importance in vascular access for hemodialysis

Variação anatômica da veia jugular interna e sua importância no acesso vascular para hemodiálise

Aline Ioshie Akamine Asari<sup>1</sup> (10), Ricardo André Viana Barros<sup>1</sup> (10), Marcos Aurélio Perciano Borges<sup>1</sup> (10)

#### **Abstract**

The right internal jugular vein is considered the best route for vascular access, because of low complication rates and satisfactory flow during hemodialysis, due to its straight route to the right atrium. This paper reports the identification, prior to puncture, of an anatomic variant position of the internal jugular vein in relation to the common carotid artery. The benefit of this prior identification is highlighted, emphasizing the importance of performing vascular Doppler ultrasound rather than using only external anatomical observation for puncture of the internal jugular vein.

**Keywords:** renal insufficiency; renal dialysis; anatomic variation, embryology; ultrasonography.

A veia jugular interna direita é considerada a melhor via para um acesso vascular, devido a baixas taxas de complicação e ao fornecimento de fluxo satisfatório durante a hemodiálise dado seu trajeto mais retilíneo para o átrio direito. O presente estudo relata a identificação, prévia à punção, de uma variação anatômica da posição da veia jugular interna em relação à artéria carótida comum. Destaca-se o benefício dessa identificação prévia, enfatizando-se a importância de se realizar a ultrassonografia vascular com Doppler em detrimento de utilizar somente reparos anatômicos externos para a punção da veia jugular interna.

Palavras-chave: insuficiência renal; diálise renal; variação anatômica; embriologia; ultrassonografia.

How to cite: Akamine-Asari Al, Barros RAV, Borges MAP. Anatomic variant of the internal jugular vein and its importance in vascular access for hemodialysis. J Vasc Bras. 2019;18: e20190014. https://doi.org/10.1590/1677-5449.190014

Conflicts of interest: No conflicts of interest declared concerning the publication of this article. Submitted: February 19, 2019. Accepted: July 22, 2019.

<sup>&</sup>lt;sup>1</sup> Hospital de Base do Distrito Federal – HBDF, Unidade de Cirurgia Vascular, Brasília, DF, Brasil. Financial support: None.

### INTRODUCTION

The internal jugular vein (IJV) is an extremely important option for central venous access for many different purposes, including hemodialysis (HD), for example. The IJV and the other cephalic veins undergo a complicated process of embryonic development, with countless opportunities for abnormal development, regressions, or anastomoses, creating many different anatomic variants.<sup>1</sup>

Before puncturing the IJV, it is imperative to identify the anatomic structures of the specific patient involved, in order to avert complications such as inadvertent arterial puncture, pneumothorax, hemothorax, chylothorax, hematoma, brachial plexus injury, gaseous emboli, catheter knotting, arrhythmia, arteriovenous fistula, ruptured right atrium, vocal chord paralysis, and severe respiratory obstruction. These complications all contribute to increased morbidity, extended hospital stays, and increased hospital costs.<sup>2-5</sup>

Variants in the positions of the vessels commonly employed for catheter access comprise a pitfall that increases complication rates.<sup>2,3</sup> This is why detecting anatomic variants of the IJV using vascular ultrasound with Doppler (USD) results in higher insertion success rates, as emphatically recommended by the National Kidney Foundation (NKF KDOQI)<sup>TM</sup> since 1997.<sup>6</sup>

This article describes identification of an anatomic variant in the position of the IJV in relation to the common carotid artery (CCA) using USD and discusses, with a review of the literature, the benefits of employing this practice before puncturing the IJV.

### ■ CASE DESCRIPTION

A 76-year-old male patient with chronic renal failure with indications for HD underwent USD of the cervical and proximal veins of the upper limbs for analysis and selection of the ideal vein for puncture and insertion of the HD catheter.

The ultrasound scan (Philips<sup>©</sup> Affiniti 50) with linear transducer (L/12-3 MHz), detected the right IJV in the expected anatomic position, i.e. superficial and lateral to the right CCA, but showed an anatomic variant of the left IJV, which had an adequate diameter but was located medially and at the same level as the path taken by the left CCA (Figures 1 and 2).

#### DISCUSSION

The IJV is responsible for drainage of the majority of the structures in the cranial cavity and the deeper portions of the face and neck.<sup>7</sup> It originates at the base of the skull, in the posterior compartment of the jugular foramen, running distally in the vertical direction within the carotid sheath. Its route runs lateral to the internal carotid branch and the CCA.<sup>7</sup>

The IJV is the largest vein in the head and neck region and as the continuation of the sigmoid sinus it drains the intracranial, orbital, and superficial structures of the face and neck.<sup>8,9</sup>

During development of the cranium, the first vessel identified is the ventral pharyngeal vein, which drains the major part of the mandible bone and the hyoid arch to the common cardinal vein. As the neck grows longitudinally, its drainage derives the cranial portion

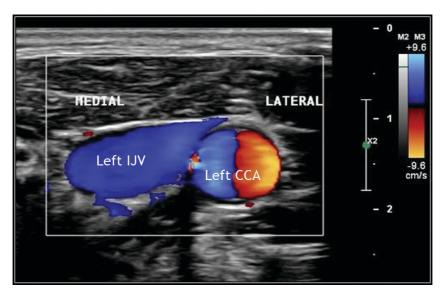

Figure 1. Vascular ultrasound with Doppler (mode B) of the left cervical area, showing the position of the internal jugular vein medial to the path of the common carotid artery (at the same level and at a distance < 10 mm).

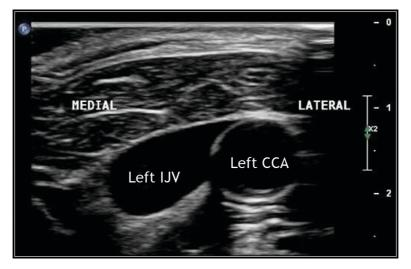

Figure 2. Vascular ultrasound with color Doppler of the left cervical area, showing the position of the internal jugular vein (IJV) medial to the path of the common carotid artery (CCA).

of the precardinal veins, also known as the anterior cardinal veins. These, in turn, will become the right and left internal jugular veins.<sup>8,10</sup>

The medical literature contains a small number of studies investigating anatomic variants of the IJV, primarily with fetal samples. Pillay et al. described the results of dissections of 80 fetuses, demonstrating that 1/80 (1%) specimens exhibited a Y-shaped IJV; 2/80 (3%) specimens had an IJV divided in two that were tributaries of the external jugular vein superiorly and inferiorly.

Mumtaz and Singh<sup>11</sup> conducted a review analyzing 1,197 cases, reporting the following IJV variants: bifurcation (4 cases), duplication (14), fenestration (16), trifurcation (1) and posterior tributary (5). They did not report variants involving a jugular vein lateral to the CCA.

In the majority of clinical conditions, access to the IJV is easily obtained using external anatomic references, which is a technique that is considered safe and easy, with success rates of 85 to 99%, and is therefore used by physicians working in several different specialties. However, difficulties can occur in a significant percentage of cases. The rate of puncture failure with this access varies from 7 to 19.4%, depending on the experience of the operator.<sup>5,12</sup>

A study conducted in July 2016 showed that Brazil had an estimated 122,825 patients on dialysis, 92% of whom were on HD and 8% of whom were on peritoneal dialysis. A central venous catheter is used in 20.5% of cases.<sup>13</sup>

Complications related to central venous puncture for HD catheter fitting can be divided into three categories: mechanical, thromboembolic, and infectious.

Anatomic variants are potential causes of mechanical complications, identified in 30% of cases, according to Gallieni. <sup>12</sup> In the Western population, anatomic variant rates exceeding 12% of patients have been reported, mostly small venous diameters. The IJV is generally at least twice the size of the CCA, at around 9.1 to 10.2 mm.

Anatomic assessment of the IJV in patients with uremia can be performed using USD to analyze: vein diameter, considering  $\geq 5$  mm adequate; normal location in relation to the CCA, i.e., superficial and lateral with a maximum distance of 10 mm between them; and unilateral or bilateral occurrence.<sup>2</sup>

Doppler ultrasound increases the safety and efficacy of the technique for percutaneous cannulation of the IJV and can guide the puncture needle and rapidly establish reasons for failure, reducing risk and patient discomfort. The technique is useful when an anatomic reference is distorted or cannot be located, as can happen in patients with short necks, obesity, or a history of previous punctures, or who have undergone radiotherapy and surgery in the neck area.<sup>5</sup>

In a study by Denys and Uretsky<sup>5</sup> that analyzed 200 patients, 5.5% had an IJV that did not correspond to the site predicted by external markings. In 3%, the IJV was in the expected position, but with a small caliber, making it a difficult target. In 8.5% of cases, the IJV anatomy was sufficiently aberrant to complicate access via blind methods. These findings could contribute to the 10% failure rate even with experienced operators when the puncture by anatomic observation technique is used. The risk increases the more medial the puncture site.

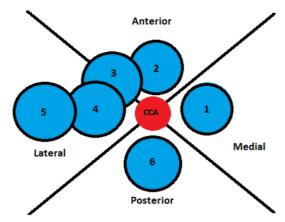

Figure 3. Diagram illustrating the relationship between the left internal jugular vein (IJV) and the left common carotid artery (CCA), shown in the center in red. 1. IJV medial of the CCA, incidence of 0-5.5% of cases; 2. IJV anterior of the CCA, 0-16%; 3. IJV anterolateral of the CCA, 9-92%; 4. IJV lateral of the CCA, 0-84%; 5. IJV more than 10 mm lateral of the CCA, 0-4%; 6. IJV posterior of the CCA, 0-9%.

In a study by Prasad et al., <sup>14</sup> the IJV was in the lateral and anterolateral position in 86.66% of cases on the right and in 85% on the left, which is the safe position for anatomic reference-based puncture. In a survey conducted by Maecken and Grau, <sup>15</sup> the rate of an IJV medial of the CCA found in studies that used ultrasound varied from 0 to 5.5%, as illustrated in Figure 3. Lim et al. <sup>16</sup> analyzed tomographic images, identifying an IJV medial of the CCA in 1.1% of cases, confirming the rarity of finding the vein completely medial of the artery.

Figure 3 illustrates the possible anatomic variants of the IJV, on the left in this case, as in our case report. It also shows the frequencies of each finding in the review performed by Maecken and Grau. <sup>15</sup> Cases in which the IJV was not located or was thrombosed accounted for 18% of the total.

The most recent KDOQI guidelines set an objective of 65% autogenous accesses for dialysis patients, with a rate of catheter use of less than 10% in the absence of a satisfactory autogenous access. Patency rates for prosthetic accesses should exceed 2 years, with a thrombosis rate of less than 0.5 episodes/patient year, and an infection rate lower than 10% over the service life of the access.<sup>17</sup>

In view of the above, it is clear how important it is to use USD to locate and to judge the feasibility of puncture of the IJV, or any other central vein, in patients with a need for HD access, thereby preventing complications that could be caused by anatomic variations.

## REFERENCES

- Bertha A, Rabi S. Anatomical variations in termination of common facial vein. J Clin Diagn Res. 2011;5(1):24-7.
- Lin BS, Kong CW, Tarng DC, Huang TP, Tang GJ. Anatomical variation of the internal jugular vein and its impact on temporary haemodialysis vascular access: an ultrasonographic survey in uraemic patients. Nephrol Dial Transplant. 1998;13(1):134-8. http://dx.doi.org/10.1093/ndt/13.1.134. PMid:9481729.
- Asouhidou I, Natsis K, Asteri T, Sountoulides P, Vlasis K, Tsikaras P. Anatomical variation of left internal jugular vein: clinical significance for an anaesthesiologist. Eur J Anaesthesiol. 2008;25(4):314-8. http://dx.doi.org/10.1017/S0265021508003700. PMid:18289445.
- Souza CG, Dias LPC, Vargas R, Nascimento LAD, Volino-Souza M, Oliveira GV. Rare variation of the right internal jugular vein: a case study. J Vasc Bras. 2018;17(4):358-61. http://dx.doi. org/10.1590/1677-5449.007018. PMid:30787958.
- Denys BG, Uretsky BF. Anatomical variations of internal jugular vein location: impact on central venous access. Crit Care Med. 1991;19(12):1516-9. http://dx.doi.org/10.1097/00003246-199112000-00013. PMid:1959371.
- Borges MAP. Ecografia vascular com Doppler no implante de cateter para hemodiálise. In: Borges MAP. Ecografia vascular com Doppler no acesso para hemodiálise. Editora Ser; 2009. p. 81-90.
- Testut L. Angiologia e sistema nervoso central. In: Testut L. Tratado de anatomia humana. 40. ed. Paris: Octave Doin; 1900. 958 p.
- Vaida MA, Niculescu V, Motoc A, Bolintineanu S, Sargan I, Niculescu MC. Correlations between anomalies of jugular veins and areas of vascular drainage of head and neck. Rom J Morphol Embryol. 2006;47(3):287-90. PMid:17308690.
- Pillay P, Ishwarkumar S, Satyapal KS. Variations of the external and internal jugular veins: a fetal study. Int J Morphol. 2018;36(1):145-8. http://dx.doi.org/10.4067/S0717-95022018000100145.
- 10. Byung-Boong LEE. Embryological basis of venous anomalies. Phlebolymphology. 2012;19(4):170-81.
- Mumtaz S, Singh M. Surgical review of the anatomical variations of the internal jugular vein: an update for head and neck surgeons. Ann R Coll Surg. 2019;101(1):2-6. http://dx.doi.org/10.1308/ rcsann.2018.0185. PMid:30322289.
- 12. Lorchirachoonkul T, Ti LK, Manohara S, et al. Anatomical variations of the internal jugular vein: implications for successful cannulation and risk of carotid artery puncture. Singapore Med J. 2012;53(5):325-8. PMid:22584972.
- Sesso RC, Lopes AA, Thomé FS, Lugon JR, Martins CT. Inquérito brasileiro de diálise crônica 2016. J Bras Nefrol. 2017;39(3):261-6. PMid:29044335.
- Prasad SR, Kumar JS, Reddy CK, Maheshwar UM. Ultrasonographic study of anatomical characteristics of internal jugular vein in relation to common carotid artery. J Dr NTR Univ Health Sci. 2014;3(2):97-101. http://dx.doi.org/10.4103/2277-8632.134847.
- Maecken T, Grau T. Ultrasound imaging in vascular access. Crit Care Med. 2007;35(5, Suppl):S178-85. http://dx.doi.org/10.1097/01. CCM.0000260629.86351.A5. PMid:17446777.
- Lim CL, Keshava SN, Lea M. Anatomical variations of the internal jugular veins and their relationship to the carotid arteries: a CT evaluation. Australas Radiol. 2006;50(4):314-8. http://dx.doi. org/10.1111/j.1440-1673.2006.01589.x. PMid:16884415.
- Woo K, Rowe VL. Acesso para hemodiálise: cateteres para diálise.
   In: Cronenwett JL, Johnston KW. Rutherford's cirurgia vascular. 8.
   ed. Rio de Janeiro: Elsevier; 2016. p. 1099-1108.

#### Correspondence

Aline Ioshie Akamine Asari Instituto Hospital de Base do Distrito Federal – IHB, Unidade de Cirurgia Vascular SMHS -Área Especial, Q. 101 - Asa Sul CEP 70330-150 - Brasília (DF), Brazil Tel.: +55 (61) 3315-1437 E-mail: aline.akamine@gmail.com

#### Author information

AIAA - Resident, Unidade de Cirurgia Vascular Periférica, Instituto Hospital de Base do Distrito Federal (IHB). RAVB - Assistant physician, Unidade de Cirurgia Vascular Periférica, Instituto Hospital de Base do Distrito Federal (IHB); Former Preceptor, Residência de Cirurgia Vascular, IHB; Former Chief, Unidade de Cirurgia Vascular Periférica, Hospital de Base do Distrito Federal (HBDF).

MAPB - Assistant physician, Unidade de Cirurgia Vascular Periférica, Instituto Hospital de Base do Distrito Federal (IHB); Supervisor, Residência de Cirurgia Vascular, IHB.

#### Author contributions

Conception and design: MAPB
Analysis and interpretation: AIAA, MAPB, RAVB
Data collection: MAPB
Writing the article: AIAA, MAPB, RAVB
Critical revision of the article: AIAA, MAPB, RAVB
Final approval of the article\*: AIAA, MAPB, RAVB
Statistical analysis: N/A.
Overall responsibility: AIAA, MAPB

\*All authors have read and approved of the final version of the article submitted to J Vasc Bras.