Immediate outcome of endovascular treatment of ruptured juxtarenal aneurysm with parallel stents

Resultado imediato do tratamento endovascular com stents paralelos do aneurisma roto justarrenal

Claudia Guimarães Agle¹ ¹¹¹⁰, César Amorim Pacheco Neves², Flávia Dórea Carneiro Abbehusen³, Tainã Lemos Andrade³, Filinto Marques de Cerqueira Neto⁴, Dejean Sampaio Amorim Filho⁴

Abstract

Rupture of an abdominal aortic aneurysm is an event with a high mortality rate and treatment is a medical emergency. Endovascular treatment of these aneurysms has become established as a minimally invasive alternative to classical open surgery and is now the first-choice option. However, 20 to 50% of patients with abdominal aortic aneurysms do not have anatomy favorable for endovascular treatment because of a short aneurysm neck or because visceral branches are involved by the aneurysm. We report the case of a 70-year-old patient who underwent endovascular repair of a ruptured juxtarenal aneurysm with deployment of parallel stents in the renal arteries (in a chimney technique). Clinical data and details of the procedure are reported. Technical success was achieved and there were no postoperative complications.

Keywords: ruptured aneurysm; endovascular procedures; abdominal aortic aneurysm; stents; rupture.

Resumo

A ruptura do aneurisma de aorta abdominal é um evento com alta mortalidade, e o seu tratamento nesses casos é uma emergência médica. O tratamento endovascular desses aneurismas tem se estabelecido como uma alternativa minimamente invasiva à cirurgia aberta clássica, tornando-se a opção de primeira escolha. Contudo, 20 a 50% dos pacientes portadores de aneurisma de aorta abdominal não apresentam anatomia favorável para o tratamento endovascular devido à presença de colo curto ou pelo acometimento de ramos viscerais pelo aneurisma. Relatamos um caso de uma paciente de 70 anos submetida à correção endovascular de aneurisma roto justarrenal com implante de stents paralelos para as renais (técnica de chaminé). São apresentados dados clínicos e detalhes do procedimento. O sucesso técnico foi obtido e não houve relato de complicações pós-operatórias.

Palavras-chave: aneurisma roto; procedimentos endovasculares; aneurisma da aorta abdominal; stents; ruptura.

How to cite: Agle CG, Neves CAP, Abbehusen FDC, Andrade TL, Cerqueira Neto FM, Amorim Filho DS. Immediate outcome of endovascular treatment of ruptured juxtarenal aneurysm with parallel stents. J Vasc Bras. 2021;20:e20200120. https://doi.org/10.1590/1677-5449.200120

¹Centro Universitário FTC – UniFTC, Salvador, BA, Brasil.

²Associação Bahiana de Medicina – ABM, Salvador, BA, Brasil.

³Colégio Brasileiro de Radiologia – CBR, São Paulo, SP, Brasil. ⁴Fundação Bahiana de Cardiologia – FBC, Salvador, BA, Brasil.

Financial support: None.

-mancial support: None.

Conflicts of interest: No conflicts of interest declared concerning the publication of this article. Submitted: July 03, 2020. Accepted: October 29, 2020.

The study was carried out at Fundação Bahiana de Cardiologia (FBC), Salvador, BA, Brazil.

Copyright© 2021 The authors. This is an Open Access article distributed under the terms of the Creative Commons Attribution License, which permits unrestricted use, distribution, and reproduction in any medium, provided the original work is properly cited.

INTRODUCTION

Abdominal aortic aneurysms (AAA) are a challenge for vascular surgeons, especially when they extend to the visceral vessels (complex aneurysms). Rupture of an AAA is an event with high mortality and surgical or endovascular treatment of these cases is a medical emergency. The risk of rupture of an aneurysm is proportional to its size and aneurysms measuring less than 5.4 cm have an annual rate of rupture of approximately 1%, while those exceeding 7.0 cm in diameter have an annual rate of rupture of 32.5%.¹ This risk is four times greater in women than in men.² Endovascular treatment (ET) of these aneurysms has become established as a minimally invasive alternative to classical open surgery and is now the first-choice option. This progress is primarily based on the multicenter randomized trials EVAR-1 (Endovascular Aneurysm Repair 1), DREAM (Diabetes Reduction Assessment with ramipril and rosiglitazone Medication), and OVER (Open vs. Endovascular Repair).³⁻⁶ However, 20 to 50% of patients with AAA do not have favorable anatomy for ET, because of a short neck or because visceral branches are involved by the aneurysm, and it is known that AAAs with proximal neck lengths shorter than 10 millimeters are associated with increased risk of reintervention and death.7 Feasible options for these cases include techniques using with fenestrated stents, branched stents, surgeon-modified stents, or parallel stents. The parallel stents (chimney) technique is based on placing stents into the visceral vessels in parallel with the main endograft body.8 Here, we present a case of rupture of a juxtarenal AAA that was treated at a private center in the city of Salvador, BA, Brazil, using endovascular techniques to implant parallel stents for the renal arteries.

The study was approved by the Ethics Committee at the Fundação Bahiana de Cardiologia (FBC) in Salvador, BA, Brazil (Decision number 4.341.672).

PART I - CLINICAL SITUATION

The patient was a 70-year-old female smoker with hypertension. She had been referred to the service with intense pain in the right flank and the pelvis. Investigative work-up proceeded on the basis of a diagnostic suspicion of nephrolithiasis and tomography with contrast was ordered. This examination detected an 8cm fusiform aneurysm with signs suggestive of rupture (Figure 1) and juxtarenal position (Figures 2 and 3).

In view of this presentation, the following treatment options were considered:

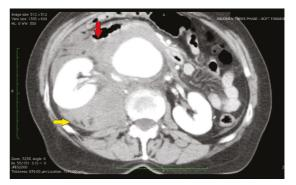

Figure 1. Angiotomography showing a ruptured abdominal aortic aneurysm (AAA) with right-side retroperitoneal hematoma. Red arrow: aneurysm rupture (AAA wall broken). Yellow arrow: retroperitoneal hematoma

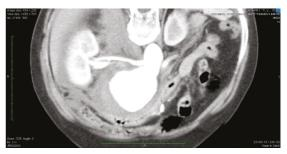

Figure 2. Angiotomography showing juxtarenal abdominal aortic aneurysm.

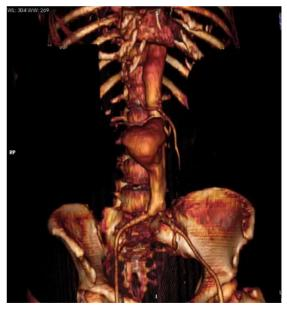

Figure 3. Tomographic reconstruction showing juxtarenal abdominal aortic aneurysm.

- 1- Endovascular procedure (fenestrated stent, branched stent, surgeon-modified stent, or a parallel stenting technique);
- 2- Conventional open surgery.

PART II - WHAT WAS DONE

The patient underwent general anesthesia and endovascular treatment was conducted. Four accesses were needed for the procedure: bilateral dissection of the common femoral arteries and puncture of both brachial arteries. A 12Fr introducer was inserted into the right femoral artery, a 16Fr introducer into the left femoral artery, and long 7Fr introducers into the brachial arteries. The left femoral artery access was used to position the main endoprosthesis body (Figure 4) GORE C3[®] (W. L. Gore & Associates, Inc., Delaware, United States) (26 x 14 x 18) close to the superior mesenteric artery. The brachial arteries were used to catheterize the renal arteries and position self-expanding covered stents VIABAHN 6 x 50 (Figure 5). The endoprosthesis body was released up to the contralateral leg, and then the renal artery stents were released (Figure 6). The right femoral artery was then used to deploy the contralateral extension of the endoprosthesis (16 x 14 x 12). Control aortography showed the endoprosthesis were leak free and the renal arteries were patent (Figures 7 and 8). A balloon was not used to fit the proximal segment of the endoprosthesis. The patient stayed in the intensive care unit (ICU) for 24 hours and was discharged from hospital after 48 hours. Control tomography at 30 days showed that the endoprosthesis and the stents in the renal arteries were well-positioned and free from signs of fracture (Figure 9).

DISCUSSION

The time to intervention has a direct impact on the results of treatment of a ruptured AAA. These patients'

diagnosis must be identified as early as possible, with rapid referral to a hospital that has the infrastructure needed for adequate treatment of the pathology. According to the 2018 Society for Vascular Surgery (SVS) practice guidelines, the target door-to-balloon time should be less than 90 minutes, with time zero defined as the first medical contact, and intervention defined as initial arterial access and deployment of an aortic occlusion balloon. However, while this is the recommendation, it is still a challenge to provide care in this short time frame. In 2004, the United States' National Cardiovascular Data Registry stated that just 8% patients who needed inter-hospital

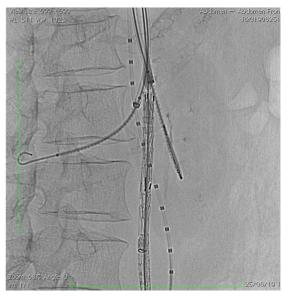

Figure 5. VIABAHN self-expanding stents positioned in the renal arteries.

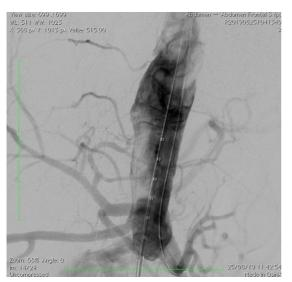

Figure 4. Endoprosthesis body positioned in the proximal aorta, with selective catheterization of the left renal artery.

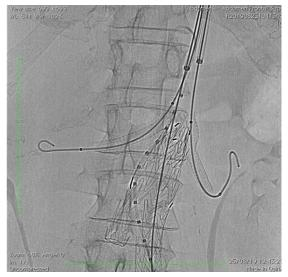

Figure 6. Endoprosthesis and self-expanding renal stents released.

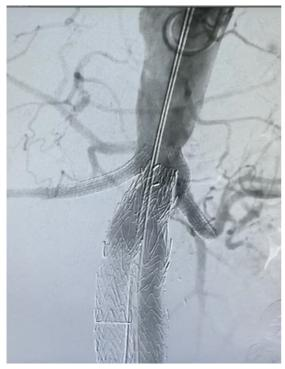

Figure 7. Control aortography showing proximal segment of the endoprosthesis free from leaks and stents correctly positioned in the renal arteries.

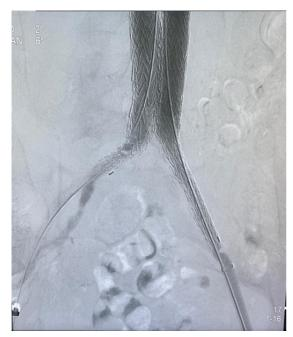

Figure 8. Control aortography showing distal segment of the endoprosthesis free from leaks.

transfer achieved the door-to-balloon time of less than 90 minutes, with a mean time of 152 minutes.⁹

Currently, ET of ruptured AAA is reserved for stable patients, because it is necessary to conduct

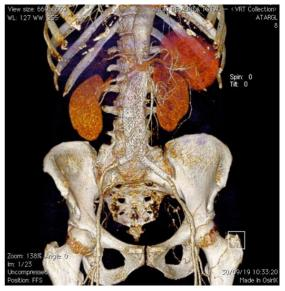

Figure 9. 30-day control angiotomography showing endoprosthesis and renal artery stents correctly positioned and free from fractures or leaks.

angiotomography in advance to define the most appropriate measures for this type of intervention. However, high-demand referral centers have protocols in place for cases that tend to benefit from resuscitative endovascular balloon occlusion of the aorta, which extends the applications of ET for unstable patients.¹⁰ It should be remembered that this conduct is not consensus, is still rarely discussed in Brazil, and was not used in our case.

A trend analysis conducted in the United States confirmed that EVAR is increasingly being used to treat ruptured AAA and that the trend is associated with reduced mortality. The analysis also showed that results are better when EVAR for ruptured aneurysms is performed at teaching hospitals and high-volume centers. When anatomically favorable, the option for ET rather than open surgery was classified as having a strong recommendation level (level 1).¹¹ In Brazil, the Brazilian Guidelines for AAA Treatment, published by the Brazilian National Health Service's (SUS -Sistema Único de Saúde) National Commission for Technology Adoption (CONITEC), state that stable ruptured AAAs with anatomy favorable for treatment with EVAR (confirmed with computed tomography) should be treated on an emergency basis with open surgery or EVAR, depending on the experience of the surgical team and availability of the materials needed.²

The randomized multicenter IMPROVE trial (Immediate Management of Patients with Ruptured Aneurysm: Open Vs. Endovascular Repair) demonstrated similar 30-day mortality for open repair (37.4%) and endovascular repair (EVAR) (35.4%). However, EVAR

had a shorter length of hospital stay. There is also a trend for better results in women.¹²

The endoprostheses account for a significant proportion of the cost of EVAR (34-52%), but this expenditure is compensated by the shorter length of hospital stay, which differentiates EVAR from open repair. However, significant differences in cost are not observed over the long term because of the need for follow-up with imaging exams and reinterventions after EVAR. Patients treated with EVAR generally have better health-related quality of life during the first 12 months, although studies have not shown significant differences after the first year.¹³

Benefits of the endovascular procedure compared to open repair include its reduced invasivity, avoiding laparotomy, vascular control under local anesthesia, hemodynamic stability, permissive hypotension during the entire procedure, and selective aortic occlusion to reduce retroperitoneal hemorrhage. This can result in a shorter duration operation, less blood loss, and reduced perioperative cardiopulmonary morbidity and mortality, possibly resulting in better 30-day mortality outcomes and better long-term outcomes.¹⁴ However, it is important to be alert to the size of the aneurysm to be repaired, because it has been reported that the larger the diameter of the AAA, primarily observed in cases with rupture, the stronger the association with reintervention rates.¹⁵

The parallel stenting technique consists of placing covered stents in the visceral arteries, in parallel with the body of the aortic endoprosthesis. The method is known as a periscope technique when placed retrograde to the direction of blood flow and as chimney, snorkel, or sandwich techniques when placed in the direction antegrade to flow. Normally, for ET of AAA, 10 to 15% endoprosthesis oversizing is used. However, with the chimney technique, greater oversizing (30%) is needed to avoid the possibility of gutter leaks. It is also important to ensure an overlap (length) of at least 5 cm of the parallel stent, ending 1 cm above the aortic endoprosthesis.¹⁶ Ballooning should not be used to fit the graft to the aorta because of risk of compression of the parallel visceral stents.

The decision to choose the chimney technique was made for several reasons: easy access to the materials needed for ET, a team with experience in the technique, and the possibility of providing treatment in a short period. Additionally, use of a fenestrated stent was restricted by the time taken for manufacture (6-8 weeks), since they must be custom-made for each case. Branched endoprostheses could not be used because of the need for a minimum diameter of 34 mm. In turn, off-the-shelf endoprostheses are still only available on the market with four branches or fenestrations (which was unsuitable for this case in which there was only a need to cover the renal arteries).¹⁷

Finally, with regard to surgeon-modified endoprostheses, they demand greater experience with handling and modification of the devices. There is also always a risk of contamination of the device.¹⁸

There is a growing tendency, and evidence to support, use of the chimney technique in this highrisk group of patients, primarily related to the low early mortality and complication rates. Results for the multicenter PERICLES¹⁹ study (Prospective study for improvement of colonoscopy bowel preparation procedure by software supported visualization) in 2015, included 517 patients treated with the chimney technique, with a total of 898 chimney prostheses. The mean follow-up time was 17 months, and the survival rate in a cohort of high-risk patients was 79%, with primary patency of 94% and secondary patency of 95%. Additionally, a French study published in 2014 did not detect significant differences in short or medium term results between patients treated with the chimney technique and the fenestrated technique to repair juxtarenal AAA. Therefore, the chimney technique should be considered as a valid, off-theshelf, and immediately available option for treating complex aneurysms in a group of high-risk patients.¹⁹

We therefore conclude that, in this case, ET with the technique employing an endoprosthesis with parallel stents (chimney) for a complex ruptured AAA proved to be an excellent treatment option. This was primarily due to its availability at the time of the emergency. It is a feasible and reproducible technique, in addition to being inexpensive in comparison with other endovascular techniques. Further studies are needed to assess the role of ET in treatment of ruptured AAA over the long term.

REFERENCES

- Badger SA, Harkin DW, Blair PH, Ellis PK, Kee F, Forster R. Endovascular repair or open repair for ruptured abdominal aortic aneurysm: a Cochrane systematic review. BMJ Open. 2016;6(2):e008391. http:// dx.doi.org/10.1136/bmjopen-2015-008391. PMid:26873043.
- Magliano CA, Senna K, Santos M. Diretriz brasileira para o tratamento do aneurisma de aorta abdominal. CONITEC. 2017;240:1-55.
- Greenhalgh RM, Brown LC, Kwong GP, Powell JT, Thompson SG, EVAR trial participants. Comparison of endovascular aneurysm repair with open repair in patients with abdominal aortic aneurysm (EVAR trial 1), 30-day operative mortality results: randomised controlled trial. Lancet. 2004;364(9437):843-8. http://dx.doi. org/10.1016/S0140-6736(04)16979-1. PMid:15351191.
- EVAR trial participants. Endovascular aneurysm repair and outcome in patients unfit for open repair of abdominal aortic aneurysm (EVAR trial 2): randomised controlled trial. Lancet. 2005;365(9478):2187-92. http://dx.doi.org/10.1016/S0140-6736(05)66628-7. PMid:15978926.

- Prinssen M, Verhoeven EL, Buth J, et al. A randomized trial comparing conventional and endovascular repair of abdominal aortic aneurysms. N Engl J Med. 2004;351(16):1607-18. http:// dx.doi.org/10.1056/NEJMoa042002. PMid:15483279.
- Lederle FA, Freischlag JA, Kyriakides TC, et al. Long-term comparison of endovascular and open repair of abdominal aortic aneurysm. N Engl J Med. 2012;367(21):1988-97. http://dx.doi.org/10.1056/ NEJMoa1207481. PMid:23171095.
- Aburahma AF, Campbell JE, Mousa AY, et al. Clinical outcomes for hostile versus favorable aortic neck anatomy in endovascular aortic aneurysm repair using modular devices. J Vasc Surg. 2011;54(1):13-21. http://dx.doi.org/10.1016/j.jvs.2010.12.010. PMid:21324631.
- Faruqi RM, Chuter TA, Reilly LM, et al. Endovascular repair of abdominal aortic aneurysm using a pararenal fenestrated stent-graft. J Endovasc Surg. 1999;6(4):354-8. http://dx.doi.org/10.1583/1074-6218(1999)006<0354:EROAAA>2.0.CO;2. PMid:10893139.
- Chaikof EL, Dalman RL, Eskandari MK, et al. The Society for Vascular Surgery practice guidelines on the care of patients with an abdominal aortic aneurysm. J Vasc Surg. 2018;67(1):2-77.e2. http://dx.doi.org/10.1016/j.jvs.2017.10.044. PMid:29268916.
- Hofmeister S, Thomas MB, Paulisin J, Mouawad NJ. Endovascular management of ruptured abdominal aortic aneurysms and acute aortic dissections. Vasa. 2019;48(1):35-46. http://dx.doi. org/10.1024/0301-1526/a000760. PMid:30407131.
- Mureebe L, Egorova N, Giacovelli JK, Gelijns A, Kent KC, McKinsey JF. National trends in the repair of ruptured abdominal aortic aneurysms. J Vasc Surg. 2008;48(5):1101-7. http://dx.doi.org/10.1016/j. jvs.2008.06.031. PMid:18771883.
- Powell JT, Sweeting MJ, Thompson MM, et al. Endovascular or open repair strategy for ruptured abdominal aortic aneurysm: 30 day outcomes from IMPROVE randomised trial. BMJ. 2014;348:f7661. http://dx.doi.org/10.1136/bmj.f7661. PMid:24418950.
- Kayssi A, DeBord Smith A, Roche-Nagle G, Nguyen LL. Healthrelated quality-of-life outcomes after open versus endovascular abdominal aortic aneurysm repair. J Vasc Surg. 2015;62(2):491-8. http://dx.doi.org/10.1016/j.jvs.2015.05.032. PMid:26211382.
- Böckler D, Holden A, Krievins D, et al. Extended use of endovascular aneurysm sealing for ruptured abdominal aortic aneurysms. Semin Vasc Surg. 2016;29(3):106-13. http://dx.doi.org/10.1053/j. semvascsurg.2016.09.002. PMid:27989315.
- Karthikesalingam A, Holt PJ, Vidal-Diez A, et al. Predicting aortic complications after endovascular aneurysm repair. Br J Surg. 2013;100(10):1302-11.http://dx.doi.org/10.1002/bjs.9177.PMid:23797788.
- Lobato AC, Camacho-Lobato L. A new technique to enhance endovascular thoracoabdominal aortic aneurysm therapy--the sandwich procedure. Semin Vasc Surg. 2012;25(3):153-60. http:// dx.doi.org/10.1053/j.semvascsurg.2012.07.005. PMid:23062495.
- 17. Hu Z, Li Y, Peng R, et al. Multibranched stent-grafts for the treatment of thoracoabdominal aortic aneurysms: a systematic review and meta-analysis. J Endovasc Ther. 2016;23(4):626-33. http://dx.doi. org/10.1177/1526602816647723. PMid:27170149.

- Kansagra K, Kang J, Taon MC, et al. Advanced endografting techniques: snorkels, chimneys, periscopes, fenestrations, and branched endografts. Cardiovasc Diagn Ther. 2018;8(Suppl 1);5175-83. http://dx.doi.org/10.21037/cdt.2017.08.17. PMid:29850429.
- Stenson KM, De Bruin JL, Holt PJ, Loftus IM, Thompson MM. Extended use of endovascular aneurysm sealing: chimneys for juxtarenal aneurysms. Semin Vasc Surg. 2016;29(3):120-5. http:// dx.doi.org/10.1053/j.semvascsurg.2016.11.006. PMid:27989317.

Correspondence

Dejean Sampaio Amorim Filho Fundação Bahiana de Cardiologia Rua das Hortências, 326 - Itaigara CEP 41810-010 - Salvador (BA), Brasil Tel.: +55 (71) 98201-3391 E-mail: dejean.a@terra.com.br

Author information

CGA - Medical student, Centro Universitário FTC (UniFTC); Member, Liga de Angiologia e Cirurgia Vascular da Bahia (LACIV). CAPN - Board certified in Cirurgia Vascular, with expertise in Angiorradiologia and Cirurgia Endovascular; Full member, Sociedade Brasileira de Angiologia e de Cirurgia Vascular (SBACV); Technical diretor at Clínica Angiomed; Diretor of Defesa Profissional, Associação Bahiana de Medicina (ABM). FDCA - Board certified in Cirurgia Vascular, Sociedade Brasileira de Angiologia e de Cirurgia Vascular (SBACV) and board certified in Ecografia Vascular, Colégio Brasileiro de Radiologia (CBR). TLA - Board certified in Cirurgia Vascular with expertise in Angiorradiologia and Cirurgia Endovascular, Sociedade Brasileira de Angiologia e de Cirurgia Vascular (SBACV); Board certified in Ecografia Vascular, Colégio Brasileiro de Radiologia (CBR). FMCN - Board certified in Cirurgia Cardiovascular with expertise in Tratamento Endovascular das Cardiopatias Estruturais; Associate member, Sociedade Brasileira de Angiologia e de Cirurgia Vascular (SBACV) and group coordinator of Cirurgia Cardiovascular at Fundação Bahiana de Cardiologia (FBC). DSAF - board certified in Cirurgia Vascular with expertise in Angiorradiologia e Cirurgia Endovascular; Full member, Sociedade Brasileira de Angiologia e de Cirurgia Vascular (SBACV); Advisor, Conselho Regional de Medicina do Estado da Bahia (CREMEB), administrative director at Clínica CEAVE, director of Defesa Profissional, SBACV-BA and director of Delegacias Regionais at Associação Bahiana de Medicina.

Author contributions

Conception and design: CGA, DSAF Analysis and interpretation: DSAF, CGA Data collection: DSAF, CAPN, FDCA, TLA, FMCN, CGA Writing the article: CGA, DSAF Critical revision of the article: DSAF Final approval of the article*: CGA, DSAF, CAPN, FDCA, TLA, FMCN Statistical analysis: N/A. Overall responsibility: DSAF, CAPN

*All authors have read and approved of the final version of the article submitted to J Vasc Bras.