Endovascular treatment for superior mesenteric artery pseudoaneurysm: case report

Tratamento endovascular de pseudoaneurisma de artéria mesentérica superior: relato de caso

Felipe Nasser¹, Breno Boueri Affonso², Seleno Glauber de Jesus-Silva³, Raimundo Teixeira de Araújo Júnior⁴, Mário Sérgio Duarte Andrioli⁵, Juliana Carvalho de Campos⁶, Rogério Carballo Afonso⁷, Ben-Hur Ferraz-Neto⁸

Abstract

Pseudoaneurysm of the superior mesenteric artery is a rare disease, however it is associated with a high incidence of rupture and mortality. The etiology is usually infectious and diagnosis is commonly made by means of occasional imaging. Historically, the treatment of choice has been open surgical repair; however it is associated with numerous complications and technical difficulties. We reported a case of a pseudoaneurysm of superior mesenteric artery in a patient with liver abscess who, after resolution of infection, underwent successfull a minimally invasive endovascular approach, with deployment of microcoils and bare stent.

Keywords: Mesenteric artery, superior, aneurysm, false, embolization, therapeutic.

Resumo

O pseudoaneurisma de artéria mesentérica superior é uma doença rara, porém com alta taxa de ruptura e mortalidade. Sua etiologia geralmente é infecciosa e comumente o diagnóstico é feito por meio de achado nos exames de imagem. Historicamente, seu tratamento de eleição tem sido o reparo cirúrgico aberto; entretanto, é associado a inúmeras complicações e dificuldades técnicas. Relatamos um caso de pseudoaneurisma de artéria mesentérica superior em um paciente portador de abscesso hepático no qual, após resolução do processo infeccioso, foi empregado, com sucesso, um tratamento minimamente invasivo endovascular, com implante de micromolas e stent não-recoberto.

Palavras-chave: Artéria mesentérica superior, falso aneurisma, embolização terapêutica.

Introduction

Aneurysms and pseudoaneurysms of the visceral arteries are rare entities that present a prevalence range of 0.1 to 2% in the general population¹. Although true superior mesenteric artery aneurysm (SMA) is rarely described in the literature, pseudoaneurysm, which is a contained rupture on the arterial wall, is the fourth most common visceral aneurysm, with a 4% prevalence. SMA pseudoaneurysms present high rupture (20 to 30%) and mortality rates (30 to 50%). Some recent reports recommend endovascular treatment as an effective minimally invasive option for these patients^{1,2}. In this paper, we describe a case of SMA pseudoaneurysm treated via endovascular approach at the Department of Interventional Radiology of Hospital Israelita Albert Einstein (HIAE).

Case description

A 53-year-old male patient was admitted with a septic abdomen and ultrasound image suggestive of right hepatic lobe abscess, between the VI and VII segments, and measuring 5.9 x 5.8 x 4.6 cm. After percutaneous drainage, a sample of the purulent secretion was sent to culture, but

Study carried out at the Department of Interventional Radiology of Hospital Israelita Albert Einstein (HIAE), São Paulo (SP), Brazil

¹ PhD; Head of the Department of Interventional Radiology of HIAE, São Paulo (SP), Brazil

² Specialist in Interventional Radiology and Endovascular Surgery; Interventional Radiologist at HIAE, São Paulo (SP), Brazil

³ Specialist in Interventional Radiology and Endovascular Surgery; Interventional Radiology at HIAE, São Paulo (SP), Brazil

⁴ Specialist in Interventional Radiology and Endovascular Surgery; Trainee at the Department of Interventional Radiology of HIAE, São Paulo (SP), Brazil

⁵ Neurointerventionist at HIAE, São Paulo (SP), Brazil

⁶ Biomedical physician at Department of Interventional Radiology of HIAE, São Paulo (SP), Brazil

⁷ Master in Surgery; Surgeon of the Team of Hepatic Transplantation at HIAE, São Paulo (SP), Brazil

⁸ PhD in Surgery; Coordinator of the Team of Transplantation at HIAE, São Paulo (SP), Brazil

No conflicts of interest were declared concerning the publication of this article Received on Nov 11, 2009; Accepted on Jan 28, 2010

J Vasc Bras. 2010;9(3):182-185.

bacterial growth was not observed. After empiric antibiotic therapy, computed tomography scan of the abdomen showed a small residual collection measuring 1.8 x 1.4 cm on the VII segment. Simultaneously, an aneurysmal dilatation was detected on the proximal SMA with luminal thrombi, determining moderate stenosis (Figure 1). After clinical improvement of the patient, angiographic examination was scheduled, along with endovascular treatment of the aneurysm.

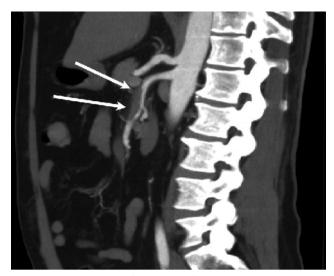

Figure 1 – CT angiography imaging showing superior mesenteric artery pseudoaneurysm with lumen compression by intramural thrombus

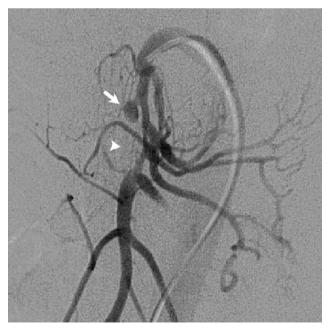

Figure 2 – Superior mesenteric CT angiography showing saccular dilatation on a proximal segment (arrow) and lumen compression next to the emergence of jejunal branches (arrowhead)

The procedure was performed under general anesthesia and clopidogrel 300 mg, an antiplatelet-aggregation agent. After femoral artery puncture and SMA catheterization, angiography showed saccular aneurysmal dilatation in its proximal third, followed by severe and extensive stenosis on the emergence of the jejunal branches, and slowing of the contrast flow to jejunoileal and colic branches, which characterize pseudoaneurysm with extrinsic compression of the arterial lumen (Figure 2). A 6-F guiding catheter was then introduced into the SMA ostium, followed by superselective catheterization of the pseudoaneurysm with microcatheter, and embolization with platinum controlledrelease microcoils. The stenosis was treated by implantation of a self-expanding nitinol stent (7 mm caliber). Control angiography showed adequate stent implantation, preservation of the trunk and branches of SMA, and improvement of blood flow to the bowel (Figure 3). One month later, CT angiography showed patency of the superior mesenteric artery and exclusion of the pseudoaneurysmal sac (Figure 4).

Discussion

The SMA aneurysm was first described by Koch in 1951. DeBakey and Cooley described, in 1953, the first successful treatment of SMA aneurysm by resection without arterial reconstruction. Its incidence is underestimated due to its location, which makes the diagnosis

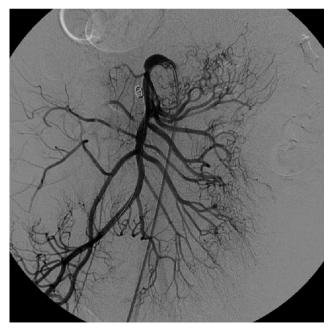

Figure $\mathbf{3}$ – Post-treatment angiography showing exclusion of pseudoaneurysm, presence of coils and improvement of intestinal branches' perfusion

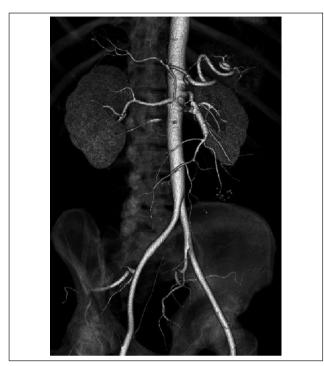

Figure 4 – CT Angiography imaging one month after embolization showing patent superior mesenteric artery

difficult. The age group most frequently affected is from 45 to 55 years old, with similar distribution between genders. About 58 to 63% of the SMA pseudoaneurysms are infectious, and the main etiologic agents are *Streptococcus ssp.* and *Staphylococcus ssp.* generally associated with endocarditis and bacteremia³. Atherosclerosis, vasculitis, fibrodysplasia, pancreatitis and even renal lithotripsy⁴ are other etiologic factors. Mitchell et al. described deficiency in the elastase/alpha-antitrypsin complex as an etiologic factor, and Tupler et al. described its association with ergotism⁵.

The SMA pseudoaneurysms are mostly asymptomatic. About 40 to 80% of the cases evolve to rupture without prodromal signs and symptoms, but 70 to 80% of the patients presenting with rupture are symptomatic, and the mortality rate is high. Pseudoaneurysm rupture causes intense acute pain with signs and symptoms of hemorrhagic shock. Physical examination may be inconclusive due to the pseudoaneurysm's location and size, but a painful and movable abdominal mass may be observed in cases of rupture⁶. Multislice CT angiography has been widely used in diagnosis because it is a non-invasive exam that assesses the aneurysm dimension, its relation to adjacent organs and the presence of intraluminal thrombi. Arteriography should be restricted to endovascular treatment. While the repair of a true visceral aneurysm is indicated when its diameter is larger than 1.5 to 2 cm – or when symptoms are present, like in cases of ruptured aneurysms and female patients in their fertile age, all cases of pseudoaneurysm must be treated regardless of size^{1,7}.

Conventional surgical treatment is still accepted as the treatment of choice in low-risk patients. Proximal and distal ligatures of the aneurysm are often performed, followed by aortomesenteric bypass with prosthetic graft⁸. This approach has the advantage of being a definitive repair with low risk of reestenosis when performed by experienced surgeons. On the other hand, its disadvantages are: higher surgical-anesthetic, hemorrhagic and infectious risks, longer learning curve, difficult surgical access and graft kinking and occlusion.

As endovascular techniques and devices have improved, the method has become the treatment of choice, especially in high-risk patients. The main advantages are the possibility of performing the procedure under local anesthesia, immediate post-procedure angiographic control, low risk of paralytic ileus, abscesses, hemorrhages, and fast patients' recovery9. The modalities of endovascular treatment are: coil or cyanoacrylate embolization (fibrous or platinum), utilization of stents (either covered or bare)^{10,11}, and, in some cases, their association^{7,12}. The first two modalities are mainly used in proximal and saccular aneurysms and pseudoaneurysms. Covered or bare stents may be used in most cases, particularly when the patency of the artery must be maintained and when favorable anatomical features are required¹³. There are also reports of transluminal thrombin injection by means of a distal embolic protection device used in carotid interventions¹⁴. Coils are metallic devices designed to cause permanent vessel thrombosis that may have controlled release, thus allowing a more precise placement. Vascular stents made of nickel-titanium alloy (nitinol) assume a malleable configuration that is more suitable to handling, which allows a better delivery into the target-artery^{15,16}. The treatment with stent demands favorable anatomical conditions such as: distal and proximal necks, adequate vessel caliber and little tortuosity. Patients who do not match these criteria are considered anatomically complex, and conventional surgical treatment is the option available. Nevertheless, with the experience acquired by the interventional radiologists and the improvement in the materials, many patients with complex anatomy have been adequately treated by minimally invasive method.

Conclusion

Endovascular approach is a current option for treating visceral aneurysms such as SMA pseudoaneurysms. The constant improvement of endovascular devices will probably allow the treatment of most patients, including those with complex anatomy. Long-term follow-up of patency is necessary for the assessment of method efficacy.

References

- Zelenock G, Stanley J. Splanchnic artery aneurysms. In: Rutherford R, editor. Vascular surgery. 5th ed. Philadelphia: WB Saunders; 2000. p.1124-39.
- 2. Mattar SG, Lumsden AB. The management of splenic artery aneurysms: experience with 23 cases. Am J Surg. 1995;169:580-4.
- 3. Dziuban EJ, Teitelbaum DH, Bakhtyar A, et al. Mesenteric pseudoaneurysm and cerebral stroke as sequelae of infective endocarditis in an adolescent. J Pediatr Surg. 2008;43:1923-7.
- Yan SL, Wu HS, Chou DA, et al. Pseudoaneurysm of superior mesentery artery branch after renal extracorporeal shock wave lithotripsy: case report and review. J Trauma. 2007;62:770-4.
- Zimmerman-Klima PM, Wixon CL, Bogey WM Jr, Lalikos JF, Powell CS. Considerations in the management of aneurysms of the superior mesenteric artery. Ann Vasc Surg. 2000;14:410-4.
- Abbas MA, Stone WM, Fowl RJ, et al. Splenic artery aneurysms: two decades experience at Mayo clinic. Ann Vasc Surg. 2002;16:442-9.
- Tulsyan N, Kashyap VS, Greenberg RK, et al. The endovascular management of visceral artery aneurysms and pseudoaneurysms. J Vasc Surg. 2007;45:276-83.
- Stone WM, Abbas MA, Cherry KJ, Fowl RJ, Gloviczki P. Superior mesenteric artery aneurysms: is presence an indication for intervention? J Vasc Surg. 2002;36:234-7.
- 9. Tessier DJ, Abbas MA, Fowl RJ, et al. Management of rare mesenteric arterial branch aneurysms. Ann Vasc Surg. 2002;16:586-0.
- **10.** Yeo KK, Dawson DL, Brooks JL, Laird JR. Percutaneous treatment of a large superior mesenteric artery pseudoaneurysm and arteriovenous fistula: a case report. J Vasc Surg. 2008;48:730-4.

- Suzuki K, Mori Y, Komada T, Matsushima M, Ota T, Naganawa S. Stent-graft treatment for bleeding superior mesenteric artery pseudoaneurysm after pancreaticoduodenectomy. Cardiovasc Intervent Radiol. 2009;32:762-6.
- 12. Ozaki T, Kimura M, Yoshimura N, et al. Endovascular treatment of spontaneous isolated dissecting aneurysm of the superior mesenteric artery using stent-assisted coil embolization. Cardiovasc Intervent Radiol. 2006;29:435-7.
- **13.** Tan M, Di Carlo A, Stein LA, Cantarovich M, Tchervenkov JI, Metrakos P. Pseudoaneurism of the superior mesenteric artery after pancreas transplantation treated by endovascular stenting. Transplantation. 2001;72:336-8.
- Juszkat R, Krasiński Z, Wykrętowicz M, Staniszewski R, Majewski W. Transarterial thrombin injection secured with an embolic protection device as a treatment for a superior mesenteric artery pseudoaneurysm. Cardiovasc Intervent Radiol. [revista eletrônica]. 2010 Jan 8. http://www.springerlink.com/content/dh61346v1uk01157/ fulltext.pdf.
- Grego FG, Lepidi S, Ragazzi R, Iurilli V, Stramanà R, Deriu GP. Visceral artery aneurysms: a single center experience. Cardiovasc Surg. 2003;11:19-25.
- **16.** Carmeci C, McClenathan J. Visceral artery aneurysms as seen in a community hospital. Am J Surg. 2000;179:486-9.

Correspondence:

Felipe Nasser Departamento de Radiologia Intervencionista do HIAE Avenida Albert Einstein, 627/701 – Morumbi CEP 05652-000 – São Paulo (SP), Brasil Fone: (11) 2151-1233 E-mail: felipenasser@einstein.br

Authors' contributions

Study conception and design: BBA, BEFN, RCA and MSDA Data analysis and interpretation: BBA and RTAJ Data collection: JCC Writing of the paper: SGJS Critical analysis: FN Final text approval*: BBA, BEFN, RCA, MSDA, RTAJ, JCC, SGJS and FN Statistical analysis: N/I Overall responsibility: BBA Financing information: N/I *All authors have read and approved the final version of the paper submitted to the J Vasc Bras.